

Case Study

Rare Presentation of Primary Uterine Teratoma with Congenital Unilateral Renal Agenesis: A Case Report

Sanini Sarah¹, Nteziyaremye Julius^{1,2}

¹Department of Obstetrics and Gynaecology, Faculty of Health Sciences, Busitema University, Uganda.

²Department of Obstetrics and Gynaecology, Mbale Regional Referral Hospital, Uganda.

I N F O

Corresponding Author:

Nteziyaremye Julius, Department of Obstetrics and Gynaecology, Mbale Regional Referral Hospital, Uganda.

E-mail Id:

jntezi@gmail.com

Orcid Id:

<https://orcid.org/0000-0002-6286-2867>

How to cite this article:

Sarah S, Julius N. Rare Presentation of Primary Uterine Teratoma with Congenital Unilateral Renal Agenesis: A Case Report. Int J Adv Res Gynaecol Obstet. 2023;1(2):31-39.

Date of Submission: 2023-03-03

Date of Acceptance: 2023-03-30

A B S T R A C T

Introduction: In gynaecology, uterine teratomas are quite uncommon. The indications and symptoms being vague, its presentation might be difficult to identify. It very seldom coexists with Congenital Unilateral Renal Agenesis (CURA). We describe a rare instance of extragonadal uterine teratoma with congenital unilateral renal agenesis in a 20-year-old nulliparous female who arrived at a tertiary care facility in eastern Uganda with vague signs and symptoms.

Case Presentation: A district hospital referred a 20-year-old nulliparous woman who had a four-year history of urinary blockage and symptoms of overflow incontinence and hesitation. Later, she had menorrhagia, dysmenorrhoea, and irregular uterine bleeding. She was found to be terribly pale and unwell upon inspection, and her blood pressure was measured at 150/90 mmHg. She was discovered to have an abnormal uterine haemorrhage, severe anaemia, congenital unilateral renal agenesis, chronic renal failure with obstructive uropathy, and uterine teratoma. She was managed on repeated blood transfusions and empirical management with antihypertensive drugs, salt and fluid restriction, and antibiotics for chronic renal disease with obstructive uropathy.

She was managed on repeated blood transfusions and empirical management with antihypertensive drugs, salt and fluid restriction, and antibiotics for chronic renal disease with obstructive uropathy.

Conclusion: The association of congenital unilateral renal agenesis with uterine teratomas affecting the corpus, cervix, and fundus is uncommon, despite the few examples of these lesions that have been reported. Additionally, it has been noted that the Mayer-Rokitansky-Kuster-Hauser (MRKH) syndrome frequently coexists with instances of renal agenesis. Hence, we encourage gynaecologists to be aware of uterine teratoma as a potential cause of irregular uterine bleeding in women of reproductive age. Additionally, if a patient presents with urinary bladder blockage or other uropathy-related symptoms, one should consider the possibility of congenital urinary diseases. Consideration should be given to collaborative management with a urologist.

Keywords: Unilateral Renal Agenesis, Uterine Teratoma, Case Report

Background

Teratoma is a tumour with elements representing differentiation from the three embryonic germ layers. It varies in both maturity and organization.¹ It was introduced by Virchow (1863) after coining it from the Greek word “teras” (monster), and the suffix-oma (derived from onkoma meaning swelling) to show that it was neoplastic. This word can be utilised to imply tumours, malignant or benign in nature, which are made up of a random mixture of tissues arising from pluripotent stem cells (actual/ potential).²

Although teratomas are the most common Germ Cell Tumours (GCT), primary ones involving the uterine corpus are rare³ despite the first descriptions of the entity predating modern times.^{2,4} Further, still the presentation of a primary uterine teratoma with Congenital Unilateral Renal Agenesis (CURA) compounds the rarity of the case. Moreover, there is no clear protocol regarding the treatment of teratomas.

We present a unique case of primary uterine teratoma with congenital unilateral renal agenesis diagnosed in a 20-year-old nulliparous that presented to our hospital with symptoms of urinary urgency that were followed by hesitancy, urinary outflow obstruction, and overflow incontinence for four years, and intermittent cephalo-caudal pattern of body swelling, dysmenorrhoea, and menorrhagia for about three and a half years. We also review and compare literature on the different treatment modalities for uterine teratomas and the challenges of diagnosis in a resource-limited setting.

Case Presentation

We present a case of a 20-year-old nulliparous lady of the Black African race from eastern Uganda. She was a primary seven graduate, unemployed and unmarried. She presented to the Gynaecology emergency ward of Mbale Regional Referral and Teaching Hospital on 6 January 2020 with a 4-year history of difficulty in passing urine, dysmenorrhoea and menorrhagia, and intermittent body swelling for 3.5 years.

History of Presenting Complaint

She was a 20-year-old, Human Immune Virus (HIV) seronegative, nulliparous, and unmarried lady who came in as a referral from a district hospital for blood transfusion and further management. She had reportedly been unwell for about 4 years. According to the referral letter, the patient had arrived at the district hospital on that very day and had a Complete Blood Count (CBC) done which indicated a haemoglobin concentration of 6.8 g/dl. However, she was referred after collapsing while coming from the washrooms. She further revealed that she had been readmitted at a district hospital following discharge about 10 days ago with a history of failure to pass urine and had had urethral

catheterisation done to relieve the urine retention. She had also been started on daily 20 mg of oral nifedipine and 40 mg of oral frusemide.

She reported that she had been unwell for the past 4 years with difficulty in passing urine, painful and increased menstrual flow (dysmenorrhoea and menorrhagia respectively), and intermittent body swelling for 3.5 years. The changes in urinary habits were preceded by urgency and later hesitancy. The mother estimated that her daughter would spend about 15 minutes urinating. Moreover, several months prior to admission, she reported episodes of complete urinary obstruction that would only be relieved by urethral catheterisation (this was done on several occasions by lower health centres). On several occasions, a catheter would be left in situ for some days for the patient to later return for its removal. Although initially, she would require catheterisation to relieve urinary retention at least once in 2 months, the situation had worsened over the past 5 months with a need for catheterisation almost on a weekly basis. The mother reported getting used to the situation, knowing that her daughter suffered from a disease that was treated by passing a catheter, so she often made frequent visits to clinics for the procedure. She also reported episodes of overflow incontinence during the obstruction. Furthermore, she reported a history suggestive of haematuria and/ or haemoglobinuria, and pyuria. Moreover, this was associated with urinary urgency, lower abdominal swelling and pain, and vomiting. The abdominal swelling was progressive in nature and more marked at the lower abdomen, worsened by the inability to pass urine and partially relieved by urethral catheterisation. Although the swelling was initially painless, it later became painful, especially during her menses and scored 9/10 on the virtual pain scale. This was associated with menorrhagia. She also had a history of intermenstrual bleeding three months prior to admission. She had her menarche at 14 years. Menses were initially regular with bleeding lasting for 3 days and usage of two pads a day on an average. She denied any involvement in penetrative vaginal intercourse or suffering from sexually transmitted diseases and stated no history of use of contraceptives.

About 3 years and 6 months ago, she noticed intermittent body swelling of cephalo-caudal pattern with a diurnal variation. It was neither associated with palpitations, easy fatigability, difficulty in breathing, cough, nor chest pain.

There was an associated loss of appetite and vomiting regardless of feeding, and episodes of fever that were treated as malaria, but with no relief. No history of early satiety, constipation, diarrhoea, eyes turning yellow, or body itching was reported.

Medical, family and psycho-social history including relevant genetic information history was unremarkable.

Examination

General Examination

She was a sick looking bedridden young lady lying in bed, in severe pain, and had a puffy face with naevi on the right cheek. She was febrile with a temperature of 37.8 °C, had moderate pallor of the mucous membranes, no features suggestive of any bleeding tendency, and SPO₂ = 93% on room air. She had non-tender bilateral pitting pedal oedema.

Systemic Examination

Cardiovascular System: Radial pulse was 80 beats/min, Blood pressure = 150/90 mm Hg, taken on the left arm in a lying position.

Respiratory System: Respiratory rate = 24 breaths/minute. No feature of respiratory distress.

Abdominal Examination Inspection: The abdomen was moderately distended, especially in the hypogastric region, and the umbilicus was inverted.

On palpation, there was tenderness at the hypogastric region and renal angles, and a 10x9 cm suprapubic mass originating from the pelvis. The mass was moderately tender, firm, smooth, round, moved with respiration, and was not associated with any bruit.

Vaginal Examination: She had a urethral catheter in situ passing straw-coloured urine. The vagina and vulva were normal. No evidence of cervical bleeding or any cervical lesions was found.

Investigations

Liver and renal function tests done on 7 January 2020 showed low albumin, elevated alkaline phosphatases = 140U/L (40 - 129), elevated ASAT/ GPT = 65U/L (8 - 48), elevated creatinine = 323 umol/L (60 - 125) and Blood Urea Nitrogen (BUN) = 7.8 mmol/L (2.7 - 7.8), K⁺ = 4.4 mmol/L (3.5 - 5.5), Na⁺ = 135.9 mmol/L (135 - 150), and Cl⁻ = 102.4 mmol/L (95 - 115) - Clinical chemistry tests done on 23 January 2020 showed low albumin 2.82 (3.8 - 5.1), elevated liver enzymes (ALT = 135 U/L, AST = 58 U/L), elevated urea = 158.7 mg/dl (10 - 50), and elevated creatinine = 9.94 mg/dl (0.5 - 0.9).

Pre-transfusion Complete Blood Count (CBC) indicated a haemoglobin concentration of 6.8 g/dl with microcytic hypochromic anaemia (Mean Corpuscular Volume, MCV = 70.1), and marked leucopenia (both total and differential count).

- Abdominal ultrasound scan done on 11 January 2020 showed a pelvic tumour and left hydronephrosis.
- Abdominal CT scan done on 14 January 2020 indicated a pelvic tumour, left hydronephrosis, and right renal agenesis.
- • Non-contrast and contrast axial CT scans of the

abdomen were done (1.0 mm and 1.5 mm).

Report: There is a large ovoid heterogeneous solid mass 112x100 mm in the pelvis continuous with and displacing the uterine body/ fundus superiorly. The mass is posterior to the urinary bladder and anterior to the rectum.

Contrast scans showed a heterogeneous enhancement of the mass. The uterine cervix was not well-depicted and there was no clear plane of separation between the mass and the uterus. There was dilatation of the left pelviccalyceal system and ureter up to its distal end. Right ureters and kidney were not visualised. A pelvic mass (teratoma) with right renal agenesis was found (Figure 1).

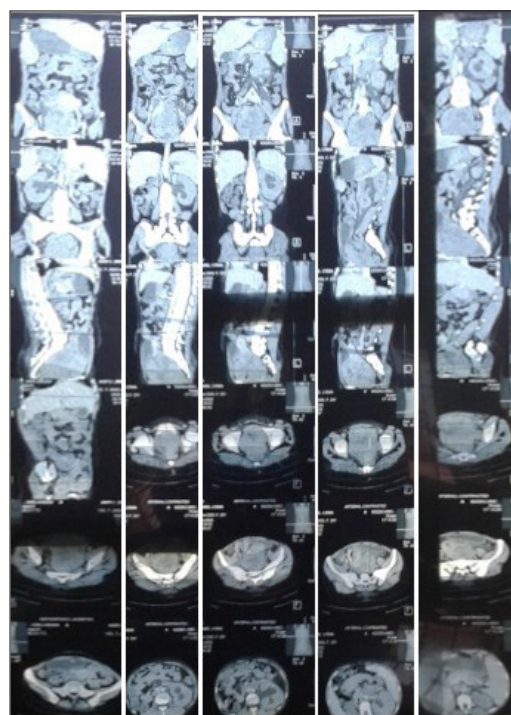

Figure 1. Radiographical Imaging showing Pelvic Mass with Right Renal Agenesis

Impression

A 20-year-old nulliparous with:

- Abnormal uterine bleeding secondary to a uterine teratoma mass measuring 112x100 mm
- Congenital unilateral renal agenesis with chronic renal failure (secondary to chronic kidney disease and obstructive uropathy)

Treatment

She had 9 blood transfusions to correct anaemia, intravenous tranexamic acid 500 mg 12 hourly for 5 days (to control bleeding), tablet Fefol (combination of 65 mg iron and 400 micrograms of folic acid), every 12 hours for iron and folic acid replenishment, intravenous (IV) iron sucrose 20 mg in 100 ml of 5% dextrose, tab nifedipine 20 mg

12 hourly, tabs captopril 6.25 mg once and IV frusemide 20 mg once daily (this was to control hypertension and relieve oedema and ascites), caps TRAP (tramadol hydrochloride and paracetamol) one tablet 12 hourly for 5 days (as analgesic), intravenous metoclopramide 10 mg 12 hourly for 5 days (this was given as an antiemetic) and intravenous ceftriaxone 2 gm once daily for five days (this is a broad-spectrum antibiotic majorly targeting gram-negative and some gram-positive organisms), intravenous metronidazole 500 mg 8 hourly for 5 days (this is to target the anaerobic organisms), and was advised limited salt intake and precaution against added table salt.

Surgical Intervention

Under general anaesthesia, she underwent exploratory laparotomy and total abdominal hysterectomy. At laparotomy, we found about 2 litres of straw-coloured peritoneal fluid with a non-offensive smell, an enlarged uterus extending out of the pelvic cavity, with an easily friable, cheese-like mass (soft consistency, and yellow colour) involving the anterior uterine wall of the uterus. The posterior uterine wall, the ovaries, and the oviducts were macroscopically normal. There was no evidence of gliomatosis peritonei. A simple Total Abdominal Hysterectomy (TAH) was done and the whole uterus specimen was preserved in formalin for histology. TAH was important in reducing the pressure effects, relieving the obstructive symptoms caused by the tumour, and then obtaining histology results.

Follow Up

1st day post-operative

The patient was admitted to a High Dependence Unit (HDU).

She was fully conscious but was in pain.

- SPO₂ = 98% on room air, pulse = 68 beats/min, regular, normal volume, BP = 140/90 mmHg, RR = 19 breaths per minute, temperature = 37.1 °C
- She had moderate pallor of the conjunctiva and mucous membranes, a puffy face, no jaundice, no cyanosis, and no dehydration. Weight was not taken because the patient was too weak to stand

Per Abdomen: Severely tender but bowel sounds present.

Days 2-3 Post-Operative

The patient stayed a further 3 days in the ward in fair condition but developed sepsis and surgical site infection on the third post-operative day. She had markedly high temperature of 38.6 °C, tachycardia with a radial pulse rate of 110 bpm, BP = 148/100 mmHg, and respiratory rate = 20 breaths/min. The urethral catheter was in situ and drained 1 litre of clear urine in 24 hours.

We substituted IV ceftriaxone with IV cefotaxime 3 gm once daily but continued with the rest of the treatment. We opened alternate sutures to allow pus drainage and a sample was taken for gram staining, culture, and sensitivity. The urine sample was also taken for gram staining, culture, and sensitivity.

She was later referred to the Mulago National Referral Hospital (the only public facility with an oncology unit and specialised renal unit) for the management of Chronic Kidney Disease (CKD) and follow-up in the Gynaecology unit on the fourth post-operative day. She had not processed the histology results since this is a paid-for service and her family had no resources at that moment.

Days 4-24 Post-Operative

She reportedly died three weeks after referral.

Limitations

Histology services are out-of-pocket expenditure for our patients and the parents did not have the money for sample processing. Histological analysis and the subsequent classification of teratoma (mature or immature) were therefore not done. Nevertheless, she was referred with her sample. Unfortunately, they reportedly decided to go back to the village because of resource constraints.

Discussion

Teratomas constitute the commonest form of germ cell tumours. They originate from a pluripotential cancerous precursor cell and can be made up of 2-3 germ layers (endoderm, mesoderm, and ectoderm) or can be monodermal. Although the recognition of teratomas stretches way back to the seventeenth century with scattered descriptions in ancient times, followed by increasingly frequent gross anatomical observations,² primary uterine teratomas have been reported highly infrequently since their first description given by Mann in 1929.^{3,4}

Clinical observations of the biological behaviour and presentation of teratomas have as well advanced from isolated descriptions of patients and case series with both extragonadal and gonadal tumours alike. Initially, teratomas were considered to be associated with demons and varying types of sexual misconduct.⁵ In due course of time, this association changed to an irregular mass made up of visceral fragments and tissues of a suppressed foetal origin (parasitic foetus) connected to an otherwise normal person (except for a few rare cases, axiation is usually absent in teratomas) because of lack of metameric segmentation or delamination of germ cell layers,² and later to the composition of teratomas being composed of various germ layer cells through a number of mechanisms.⁶

Moreover, depending on whether immature neuroectodermal tissues are present/ absent, teratomas may be categorised as mature/ immature. Immature teratomas are made up of partially differentiated somatic tissues like foetal tissue, while mature teratomas contain fully differentiated tissues like glandular epithelium, cartilage etc.⁷ We were unable to do histology and therefore we could not classify our case.

Teratomas can also be classified as either gonadal (if present in ovaries in females and testes in males) or extragonadal (especially at the sites of primordial germ cell migration along the body axis - from the pineal gland to the coccyx).⁸ Other sites' involvement is rare.² Extragonadal teratomas are rare and represent 1-2% of all germ cell tumours. They commonly develop in midline structures and are mostly retroperitoneal or mediastinal with visceral localisations hard to come by.¹⁰ Moreover, uterine teratomas are extremely rare.^{7,11}

In this case report, the tumour was extragonadal and was most likely a solid mature teratoma given the intra-operative findings.

Uterine teratomas must be distinguished from neuroectodermal tumours, perforated ovarian teratomas, and other tumours that may have multiple germ layers.

Regarding the origin/ aetiology of teratomas, theories have been advanced.¹² The first theory or gastrulation theory proposes that the remains of the primitive node or streak give rise to teratomas. The midline cells located caudally to the embryo undergo gastrulation and rapidly divide forming the three embryonic germ layers.¹³ The primitive streak reduces in size and vanishes by the third week's end.

The second/ parthenogenetic (from the Greek: parthenos - virgin, genesis - origin, interpreted as "virgin birth") theory postulates that totipotent primordial germ cells (PGCs)¹⁴ that generally grow among the yolk sac's endodermal cells close to the formation of allantois and reach the gonadal ridges by the 4th and 5th week of gestation, are the source of origin of teratomas. It is believed that there are certain cells that may not reach their destination and may become a teratoma.^{15,16}

The third theory is incomplete twinning or blastomeric theory.² This has however received little support since the karyotype of the teratoma is always 46,XX.

This 20-year-old patient was nulliparous and therefore the uterine teratoma development, in this case, does not support the blastomeric theory. This is similar to a study by Tyagi et al.¹⁷ Parthenogenetic theory (virgin birth) has been much postulated as a possible mechanism of development of such teratomas including but not limited to ovarian teratomas.^{15,16} Molecular genotyping can help answer the question of origin.¹⁸ We, therefore, envisage that this origin followed the parthenogenetic pathway.

The presentation of uterine teratomas with abnormal vaginal bleeding has been elucidated in various cases.^{3,7,19-22} This is similar to our case in terms of presentation. Our patient presented with menorrhagia and severe anaemia. However other non-specific symptoms are also common.^{3,7} The initial symptoms in our case were urinary urgency, hesitancy, urinary bladder obstruction, and periodic overflow incontinence. This presentation was similar to that of the postmenopausal patient in Morocco³ and differed from a case in Korea in which leucorrhoea was predominant.²⁰ Other cases have been asymptomatic and were discovered incidentally.²³

Radiological diagnosis of uterine teratomas can be a challenge in low-resource settings where Computed Tomography (CT) scan and Magnetic Resonance Imaging (MRI) are largely a luxury. Our patient's radiological imaging revealed a pelvic mass which could be any swelling ranging from a pelvic abscess. This is similar to a case in Tanzania in which the teratoma was diagnosed as a pelvic abscess but on an exploratory laparotomy and histopathological analysis of the excised bulky uterus, a diagnosis of teratoma was made.¹⁹ In facilities where healthcare workers can access CT and MRI, a correct diagnosis is more likely because of their higher accuracy compared to ultrasound imaging as was in our case.⁷ However, a Colour Doppler ultrasound is noted to be superior to other imaging modalities with the highest positive predictive value of 9.6 compared to 7.6 for MRI and 3.6 for CT.²⁴ In the case of this patient, a CT scan was used for diagnosis before surgery.

This patient also presented with Congenital Unilateral Renal Agenesis (CURA). The kidney starts developing from the intraembryonic mesoderm. Week 4 of Intrauterine Life (IUL) marks the beginning of this process. Intermediate mesoderm acts as the origin of a longitudinal ridge present on both sides of the dorsal aorta on the abdominal wall posteriorly. This is known as the nephrogenic cord and it stretches from the cervical region downwards to the sacral region.²⁵ Week 5 of the gestational period marks the beginning of human renal growth, which depends on the interactions between the ureteric bud of the mesonephric duct and the metanephric mesenchyme.²⁶ Failure of the ureteric bud to develop collecting ducts, renal pelvis, ureter, and the renal mesenchyme for the development of nephrons, leads to renal agenesis. It is believed to be associated with a dysfunction of the glial-derived neurotrophic factor (GDNF) - rearranged during transfection (RET) pathway. An intricate network of molecules inclusive of regulation by Eyes-absent homologue 1 (EYA1), is responsible for controlling the GDNF activation in the metanephric mesenchyme.²⁶ CURA is defined as the one-sided congenital absence of renal tissue resulting from the failure of embryonic kidney formation.²⁷

Although Congenital Bilateral Renal Agenesis (CBRA) occurs in 1 in 3000 births and is 2.5 times more common in males than in

females²⁸ as compared to CURA, which has an incidence rate of 4.0/10,000²⁹, the latter is more common because the former is incompatible with life, with the longest surviving child having lived for only 39 days.³⁰ Congenital solitary functioning kidney in one study was associated with a 53% incidence of absence of the left kidney, and 60% were found with other anomalies with urological anomalies being the single most common at 37%, while non-urological anomalies were detected in 44% of the cases (with cardiac anomalies being the most common ones).³¹ In another study done to estimate congenital unilateral renal agenesis (CURA) associated abnormalities, 31% were found to have extrarenal anomalies. Hypertension was found in 16% and microalbuminaemia was found in 21% of the patients.³² Our patient too had hypertension and hypoalbuminaemia.

CURA has been associated with gynaecological abnormalities such as Mayer-Rokitansky-Kuster-Hauser (MRKH) syndrome³³⁻³⁶, sacrococcygeal teratomas,³⁴ and ovarian agenesis.³⁷ Cases of Herlyn-Werner-Wunderlich (HWW) syndrome - a rare congenital disorder characterised by uterus didelphys, obstructed hemivagina, and renal agenesis (acronym OHVIRA

syndrome), have been described.^{38,39} Our patient did not have any of these abnormalities.

Moreover, in agreement with our findings, patients with renal abnormalities are likely to have both upper and lower genital tumours. However, this is seen more in patients with simultaneous malformations of the genital and urinary tracts.³⁵⁻³⁷ However, to the best of our knowledge, no uterine teratomas are documented in patients with CURA like ours.

Management of Uterine Teratomas

The rare occurrence of uterine teratomas is further complicated by a lack of standardised forms of management. However, a review of the literature seems to suggest that in most cases, total excision and hysterectomy are sufficient, although cases of relapse necessitating the use of chemotherapy have been reported.^{3,7,19,22,23,40,41}

By review of the literature, the presentation, site, histological types and management methods, relapses and treatment of relapses have been summarised (Table 1).

Table 1. Clinical and Histopathological Characteristics of Patients with Primary Uterine Teratomas and Mode of Management per Literature

Author	Age (Years)	Symptoms	Site of the Tumour	Histology	Treatment	Relapse (Months)	Treatment of Relapse
Our case	20	Nulliparous with recurrent urinary obstruction, urinary urgency and later overflow incontinence. Body swelling, ascites and high blood pressure, menorrhagia, dysmenorrhoea, and severe anaemia	Corpus	Not done	Hysterectomy and referred to National referral hospital	-	-
Kamgobe et al. ¹⁹	21	Abdominal distention	Corpus	Mature teratoma	Hysterectomy	None	-
El Youbi et al. ³	56	P1 + 0 with a history of dysuria, burning urination, and progressive lower abdominal distention	Corpus	Immature teratoma	Hysterectomy	Yes (3)	bleomycin, etoposide, and cisplatin-containing chemotherapy
Newsom-Davis et al. ⁷	82	Vaginal bleeding	Corpus	Immature teratoma	Hysterectomy and bilateral salpingo-oophorectomy	Yes (6)	EPx1, ETx1, TPx1 + surgery

Lim et al. ²⁰	27	Cervical polyp	Cervix	Mature teratoma with lymphoid hyperplasia	Excision	No	-
Cappello et al. ²³	55	Uterine leiomyoma	Corpus	Mature teratoma with thyroid differentiation	Hysterectomy	No	-
Wang et al. ²¹	46	Abnormal uterine bleeding	Corpus	Mature cystic teratoma	Hysterectomy	No	-
Papadia et al. ⁴⁰	58	Abnormal uterine bleeding	Corpus	Mature cystic teratoma	Excision	No	-
Gomez-Lobo et al. ²²		Nulliparous with prolonged vaginal bleeding, severe abdominal pain, symptomatic anaemia (nonpuerperal uterine inversion)	Not indicated	Immature teratoma, high grade	Excision and chemotherapy	Not specified	-
Iwanaga et al. ⁴¹	36	Pelvic pain and lower abdominal distention	Fundus	Immature teratoma, grade 3	Hysterectomy and	No	-
Ansah-Boateng et al. ⁴²	37	Vaginal bleeding	Not specified	Immature teratoma, grade 3	Hysterectomy and radiotherapy	No	-

Strength and Limitations

We were able to provide medical care based on minimal investigations, relieve the obstructive uropathy symptoms, and stop the bleeding. However, a complete workup in terms of diagnosis and follow-up of this patient was not possible due to the financial burden involved both in terms of indirect and direct medical costs such as the need to outsource tests, medications, and feeding. Symptoms of obstructive uropathy that had been accelerated by congenital unilateral renal agenesis probably needed dialysis. The death of this patient further emphasises the socio-economic aspect of the disease and how it affects the outcome.

Conclusion

Despite its rarity, the possibility of teratoma should be kept in mind in the differential diagnosis of uterine corpus tumours with abnormal uterine bleeding and urinary bladder obstruction. One needs to rule out congenital urogenital anomalies. Regarding management of the uterine teratoma, a simple total abdominal hysterectomy is sufficient in most cases but follow-up to exclude recurrence is vital.

Patient Perspective

She was able to appreciate the relief of abdominal distention

and easy passage of urine through the catheter but regretted the loss of her uterus mainly because of her nulliparity status. She hoped that the cancer had not spread.

List of Abbreviations

BEP: bleomycin, etoposide, cisplatin; CT: Computed tomography scan; CBRA: Congenital bilateral renal agenesis, CURA: Congenital unilateral renal agenesis; GDNF: glial-derived neurotrophic factor; EP: etoposide, cisplatin; ET: etoposide, paclitaxel; PGCs: primordial germ cells, HWW: Herlyn-Werner-Wunderlich syndrome; IUL: intrauterine life; MRKH: Mayer-Rokitansky-Kuster-Hauser syndrome; MRI: Magnetic Resonance Imaging; OHVIRA: obstructed hemivagina and ipsilateral renal agenesis; RET: rearranged during transfection; TP: paclitaxel, cisplatin; VAC: vincristine, actinomycin D, cyclophosphamide.

Declarations

Ethics Approval

This case report does not involve any active intervention on patients, therefore, ethics approval is not applicable.

Consent for Publication

Written informed consent was obtained from the patient for the publication of this case report and any accompanying images.

Availability of Data and Material

Data sharing is not applicable to this article as no datasets were generated or analysed for this case report.

Authors' Contributions

SS and NJ wrote the case report. NJ wrote the first manuscript. All authors read and approved the final manuscript.

Acknowledgements

We are highly indebted to our patient and all health workers in the Department of Obstetrics and Gynaecology, both at Mbale Regional Referral Hospital and Busitema University.

Funding: None

Conflict of Interest: None

References

1. Gnepp DR. Diagnostic surgical pathology of the head and neck. 2nd ed. Elsevier Health Sciences; 2009. [Google Scholar]
2. Damjanov I, Knowles BB, Solter D. The human teratomas: experimental and clinical biology. Clifton, New Jersey: Humana Press; 1983.
3. El Youbi MB, Mohtaram A, Kharmoum J, Aaribi I, Kharmoum S, Bouzoubaa A, M'rabti H, Boutayeb S, El Khannoussi B, Errihani H. Primaryimmature teratoma of the uterus relapsing as malignant neuroepithelioma: case report and review of the literature. Case Rep Oncol Med. 2013;2013:971803. [PubMed] [Google Scholar]
4. Mann W. Zwei seltene geschwulste des corpus uteri mit bemerkungen zu ihrer entstehungsweise. Virchows Archiv Patholog Anatom Physiolog Klinis Med. Aus dem Pathologischen Institut des St/idtischen Krank. 1929;273(3):663-92. German.
5. Pauly J. On dermoid cysts of the ovary. Am J Obstet Gynecol. 1875;8:404-35.
6. Parrington JM, West LF, Povey S. The origin of ovarian teratomas. J Med Genet. 1984;21(1):4-12. [PubMed] [Google Scholar]
7. Newsom-Davis T, Poulter D, Gray R, Ameen M, Lindsay I, Papanikolaou K, Butler-Manuel S, Christmas T, Townsend P, Seckl M. Case report:malignant teratoma of the uterine corpus. BMC Cancer. 2009;9:195. [PubMed] [Google Scholar]
8. Gurda GT, VandenBussche CJ, Yonescu R, Gonzalez-Roibon N, Ellis CL, Batista DA, Netto GJ. Sacrococcygeal teratomas: clinico-pathological characteristics and isochromosome 12p status. Mod Pathol. 2014;27(4):562-8. [PubMed] [Google Scholar]
9. Panesar NK, Sidhu JS. Uterine cervical teratoma with divergent neuroepithelial differentiation and development of an oligodendroglioma: report of a case and review of the literature. Ann Diagn Pathol. 2007;11(4):293-6. [PubMed] [Google Scholar]
10. Cortés J, Llompart M, Rosselló JJ, Rifa J, Mas J, Anglada P, Serra C, Cartana J. Immature teratoma primary of the uterine cervix. First case report. Eur J Gynaecol Oncol. 1990;11(1):37-42. [PubMed] [Google Scholar]
11. Takahashi O, Shibata S, Hatazawa J, Takisawa J, Sato H, Ota H, Tanaka T. Mature cystic teratoma of the uterine corpus. Acta Obstet Gynecol Scand. 1998;77(9):936-8. [PubMed]
12. Moore KL, Persaud TVN, Torchia MG. The developing human: clinically oriented embryology. 9th ed. Philadelphia: Saunders; 2011.
13. Bale PM. Sacrococcygeal developmental abnormalities and tumors in children. Perspect Pediatr Pathol. 1984;8(1):9-56. [PubMed] [Google Scholar]
14. Dehner LP. Gonadal and extragonadal germ cell neoplasia of childhood. Hum Pathol. 1983;14(6):493-511. [PubMed] [Google Scholar]
15. Carli GJ, Pereira TC. On human parthenogenesis. Med Hypotheses. 2017;106:57-60. [PubMed] [Google Scholar]
16. Linder D, McCaw BK, Hecht F. Parthenogenic origin of benign ovarian teratomas. N Engl J Med. 1975;292(2):63-6. [PubMed] [Google Scholar]
17. Tyagi SP, Saxena K, Rizvi R, Langley FA. Foetal remnants in the uterus and their relation to other uterine heterotopia. Histopathology. 1979;3(4):339-45. [PubMed] [Google Scholar]
18. Stolnicu S, Szekely E, Molnar C, Molnar CV, Barsan I, D'Alfonso V, Moldovan C, Zheng G, Ronnett BM, Soslow RA. Mature and immature solid teratomas involving uterine corpus, cervix, and ovary. Int J Gynecol Pathol. 2017;36(3):222-7. [PubMed] [Google Scholar]
19. Kamgobe E, Massinde A, Matovelo D, Ndaboine E, Rambau P, Chaula T. Uterine myometrial mature teratoma presenting as a uterine mass: a review of literature. BMC Clin Pathol. 2016;16(5):5. [PubMed] [Google Scholar]
20. Lim SC, Kim YS, Lee YH, Lee MS, Lim JY. Mature teratoma of the uterine cervix with lymphoid hyperplasia. Pathol Int. 2003;53(5):327-31. [PubMed] [Google Scholar]
21. Wang WC, Lee MS, Ko JL, Lai YC. Origin of uterine teratoma differs from that of ovarian teratoma: a case of uterine mature cystic teratoma. Int J Gynecol Pathol. 2011;30(6):544-8. [PubMed] [Google Scholar]
22. Gomez-Lobo V, Burch W, Khanna PC. Nonpuerperal uterine inversion associated with an immature teratoma of the uterus in an adolescent. Obstet Gynecol. 2007;110:491-3. [PubMed] [Google Scholar]
23. Cappello F, Barbato F, Tomasino RM. Mature teratoma of the uterine corpus with thyroid differentiation. Pathol Int. 2000;50(7):546-8. [PubMed] [Google Scholar]

24. Graham L. ACOG releases guidelines on management of adnexal masses. *Am Fam Physician*. 2008;77(9):1320-23. [PubMed] [Google Scholar]
25. Singh V. *Textbook of clinical embryology*. 1st ed. Elsevier; 2012.
26. Schedl A. Renal abnormalities and their developmental origin. *Nat Rev Genet*. 2007;8(10):791-802. [PubMed] [Google Scholar]
27. Woolf AS, Hillman KA. Unilateral renal agenesis and the congenital solitary functioning kidney: developmental, genetic and clinical perspectives. *BJU Int*. 2006;99(1):17-21. [PubMed] [Google Scholar]
28. Cardwell MS. Bilateral renal agenesis: clinical implications. *South Med J*. 1988;81(3):327-8. [PubMed] [Google Scholar]
29. Delmas HL, Kohler M, Doray B, Lemery D, Francannet C, Quistrebert J, Marie C, Perthus I. Congenital unilateral renal agenesis: prevalence, prenatal diagnosis, associated anomalies. Data from two birth-defect registries. *Birth Defects Res*. 2017;109(15):1204-11. [PubMed] [Google Scholar]
30. Davidson WM, Ross GI. Bilateral absence of the kidneys and related congenital anomalies. *J Pathol Bacteriol*. 1954;68(2):459-74. [PubMed]
31. Dursun H, Bayazit AK, Büyükc¸elik M, Soran M, Noyan A, Anarat A. Associated anomalies in children with congenital solitary functioning kidney. *Pediatr Surg Int*. 2005;21(6):456-9. [PubMed] [Google Scholar]
32. Westland R, Schreuder MF, Ket JC, Wijk JA. Unilateral renal agenesis: a systematic review on associated anomalies and renal injury. *Nephrol Dial Transplant*. 2013;28(7):1844-55. [PubMed] [Google Scholar]
33. Girma W, Woldeyes W. Leiomyoma arising from Mullerian remnant, mimicking ovarian tumor in a woman with MRKH syndrome and unilateral renal agenesis. *Ethiop J Health Sci*. 2015;25(4):381-4. [PubMed] [Google Scholar]
34. Ahmed MS, Sheeza I, Pathan H, Usman R. Unilateral renal agenesis with subseptate uterus and sacrococcygeal teratoma: a unique triad. *Indian J Radiol Imaging*. 2017;27(3):298-301. [PubMed] [Google Scholar]
35. Gaspar J, Ferreira N, Lobo L, Simao C. Unilateral renal agenesis and uterine anomalies: how and when can we make this diagnosis? *Nascer Crescer Birth Growth Med J*. 2017;26(3):195-8. [Google Scholar]
36. Shumacker HB. Congenital anomalies of the genitalia associated with unilateral renal agenesis with particular reference to true unicornuate uterus report of cases and review of the literature. *Arch Surg*. 1938;37(4):586-602. [Google Scholar]
37. Muppala H, Sengupta S, Martin JE. Unilateral absence of tube and ovary with renal agenesis and associated pyloric stenosis: communication. *Eur J Obstet Gynecol Reprod Biol*. 2008;137(1):123. [PubMed] [Google Scholar]
38. Vercellini P, Daguati R, Somigliana E, Vigano P, Lanzani A, Fedele L. Asymmetric lateral distribution of obstructed hemivagina and renal agenesis in women with uterus didelphys: institutional case series and a systematic literature review. *Fertil Steril*. 2007;87(4):719-24. [PubMed] [Google Scholar]
39. Robbins JB, Broadwell C, Chow LC, Parry JP, Sadowski EA. Müllerian duct anomalies: embryological development, classification, and MRI assessment. *J Magn Reson Imaging*. 2015;41(1):1-12. [PubMed] [Google Scholar]
40. Papadia A, Rutigliani M, Gerbaldo D, Fulcheri E, Ragni N. Mature cystic teratoma of the uterus presenting as an endometrial polyp. *Ultrasound Obstet Gynecol*. 2007;29(4):477-8. [PubMed]
41. Iwanaga S, Shimada A, Hasuo Y, Yoh S, Miyajima S, Nishimura H, Yakushiji M. Immature teratoma of the uterine fundus. *Kurume Med J*. 1993;40(3):153-8. [PubMed] [Google Scholar]
42. Ansah-Boateng Y, Wells M, Poole DR. Coexistent immature teratoma of the uterus and endometrial adenocarcinoma complicated by gliomatosis peritonei. *Gynecol Oncol*. 1985;21(1):106-10. [PubMed] [Google Scholar]